

Amyloidosis-Associated Kidney Disease

Laura M. Dember

Renal Section and Amyloid Treatment and Research Program, Boston University School of Medicine, Boston, Massachusetts

The amyloidoses are a group of disorders in which soluble proteins aggregate and deposit extracellularly in tissues as insoluble fibrils, causing progressive organ dysfunction. The kidney is one of the most frequent sites of amyloid deposition in AL, AA, and several of the hereditary amyloidoses. Amyloid fibril formation begins with the misfolding of an amyloidogenic precursor protein. The misfolded variants self-aggregate in a highly ordered manner, generating protofilaments that interact to form fibrils. The fibrils have a characteristic appearance by electron microscopy and generate birefringence under polarized light when stained with Congo red dye. Advances in elucidating the mechanisms of amyloid fibril formation, tissue deposition, and tissue injury have led to new and more aggressive treatment approaches for these disorders. This article reviews the pathogenesis, diagnosis, clinical manifestations, and treatment of the amyloidoses, focusing heavily on the renal aspects of each of these areas.

J Am Soc Nephrol 17: 3458–3471, 2006. doi: 10.1681/ASN.2006050460

The amyloidoses constitute a group of diseases in which proteins deposit extracellularly in tissues as insoluble fibrils. Renal disease is a frequent manifestation of the systemic amyloidoses and often is the major source of morbidity for individuals with these disorders. Without treatment, amyloidosis-associated kidney disease usually progresses to end-stage renal disease (ESRD). Substantial progress in understanding the process of amyloid fibril formation and the mechanisms underlying disease manifestations have led to important advances in treatment, some of which have applicability not only to the amyloidoses but also to other protein-folding disorders and deposition diseases. Although this review focuses on amyloidosis-associated kidney disease, it is important to appreciate the impact of extrarenal disease on outcomes and treatment approaches.

To date, 25 structurally unrelated proteins are known to cause amyloidosis (1). For each of these amyloidogenic “precursor proteins,” the initial step in amyloid fibril formation is a misfolding event (Figure 1). The misfolding can result from proteolytic cleavage (e.g., amyloid β protein), an amino acid substitution (e.g., transthyretin [TTR]), or intrinsic properties that become significant only at high serum concentration or in the presence of specific local factors (e.g., β 2-microglobulin). Regardless of the protein or the trigger for misfolding, the misfolded variants are highly prone to self-aggregation. The self-aggregation generates protofilaments that interact to form fibrils. Amyloid fibrils have a characteristic β -pleated sheet configuration that produces birefringence under polarized light when stained with Congo red dye (2).

Classification of the amyloidoses is based on the precursor

protein that forms the amyloid fibrils and the distribution of amyloid deposition as either systemic or localized. The major types of systemic amyloidosis are Ig light chain (AL), Ig heavy chain (AH), amyloid A (AA), the familial or hereditary amyloidoses (TTR, fibrinogen A α , lysozyme, apolipoprotein AI [apoAI], apoAII, gelsolin, and cystatin), senile systemic amyloidosis, and β 2-microglobulin (β 2m) amyloidosis (Table 1). In AL amyloidosis, an immunoglobulin (Ig) light chain or light-chain fragment produced by clonal plasma cells deposits in tissue as amyloid. Any organ except the central nervous system can be a site of AL amyloid deposition, and the kidney is affected in 50 to 80% of individuals (3–6). AA amyloidosis occurs in the setting of longstanding inflammation. The amyloidogenic protein is an N-terminal fragment of serum amyloid A (SAA), an apolipoprotein that is synthesized by the liver as an acute-phase reactant. Rheumatoid arthritis, familial Mediterranean fever (FMF), inflammatory bowel disease, and chronic infections are the diseases that most frequently underlie AA amyloidosis. In the familial amyloidoses, an inherited gene mutation renders a protein amyloidogenic. Despite the presence of the abnormal protein from birth, disease manifestations do not become apparent until adulthood, suggesting a role for aging in the amyloidogenic potential of these proteins (7). β 2m amyloidosis, also known as dialysis-related amyloidosis, occurs in ESRD but does not affect the kidney and therefore is not addressed in this review. Similarly, senile systemic amyloidosis, in which normal TTR protein forms amyloid predominantly in the heart, and localized forms of amyloidosis, in which amyloid deposition is confined to the site of precursor protein production, typically do not involve the kidney and are not addressed here.

Published online ahead of print. Publication date available at www.jasn.org.

Address correspondence to: Dr. Laura M. Dember, Renal Section, Boston University School of Medicine, EBRC 504, 650 Albany Street, Boston, MA 02118. Phone: 617-638-7331; Fax: 617-859-7549; E-mail: ldember@bu.edu

Histologic Demonstration of Amyloid

The diagnosis of amyloidosis requires histologic demonstration of amyloid deposits. This usually is accomplished by stain-

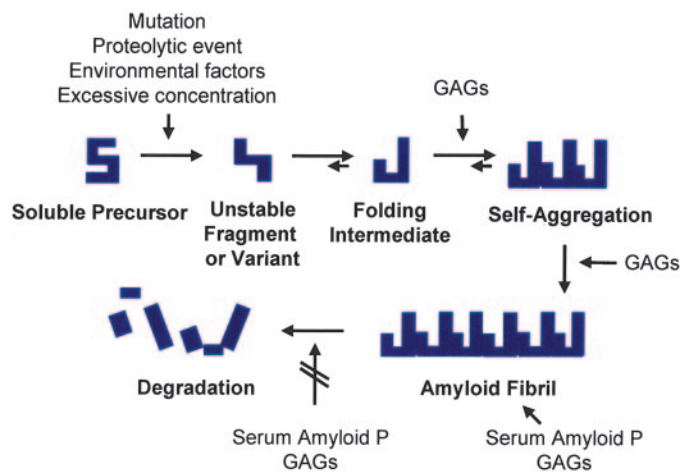

Figure 1. Amyloid fibril formation. A thermodynamically unstable precursor protein undergoes folding events that generate folding intermediates. Self-aggregation of folding intermediates yields protofilaments with high β -pleated sheet content. Amyloid fibrils consist of four to six protofilaments that are twisted around each other. Fibrillogenesis is promoted by glycosaminoglycans (GAGs), and amyloid deposits are stabilized and protected from proteolysis by GAGs and serum amyloid P (SAP), both universal components of amyloid deposits. The tissue amyloid burden is determined by the relative rates of amyloid formation and degradation. Adapted from reference 107.

ing with Congo red dye. Congo red-stained amyloid has an orange-red appearance under light microscopy and produces apple-green birefringence under polarized light. The birefringence results from the ordered intercalation of Congo red dye into the amyloid fibrils, and this optical property must be present to consider the staining Congo red positive. Congo red staining can be technically difficult, particularly if tissue sections are $<5 \mu\text{m}$ in thickness. Overstaining the tissue is an additional potential problem and can produce false-positive results. Thioflavin T, another molecule that binds to amyloid fibrils, is used less frequently than Congo red. Binding of thioflavin T to amyloid produces yellow-green fluorescence.

Any tissue can be evaluated for Congo red positivity, and the yield is greatest from sites with clinical evidence of involvement. However, if amyloidosis is suspected, the diagnosis often can be confirmed with abdominal fat aspiration rather than an invasive biopsy. The sensitivity of Congo red staining of abdominal fat is approximately 80 to 90% and 65 to 75% in AL and AA amyloidosis, respectively, but substantially lower in many of the familial amyloidoses (8). Therefore, the absence of Congo red positivity of abdominal fat does not eliminate the diagnosis. Salivary gland and rectal biopsies also are used as relatively noninvasive methods for demonstrating amyloid in tissue.

Because Congo red staining is not a routine part of the histologic evaluation of most tissues, the diagnosis of amyloidosis frequently is missed unless the disease is suspected. The likelihood of a missed diagnosis is lower with a kidney biopsy than with biopsies of other tissues because amyloid fibrils are visible by electron microscopy, a standard compo-

nent of the histologic examination of kidney. The presence of characteristic fibrils by electron microscopy should trigger confirmatory staining of the tissue with Congo red dye. However, even when electron microscopy is performed, the diagnosis of amyloidosis can be missed if fibrils are scant. Such cases sometimes are misdiagnosed as minimal-change disease (9,10).

Determination of the Type of Amyloidosis

Different types of amyloid are indistinguishable by light or electron microscopy. The most direct method for identifying the amyloidogenic protein is by mass spectrometry or amino acid sequencing of proteins that are extracted from amyloid deposits. These techniques are not available routinely and usually are not necessary unless other approaches are unrevealing. The most definitive method used in the clinical setting is immunofluorescence or immunohistochemical staining of tissue using antibodies that are directed against known amyloidogenic proteins. However, less direct methods often are required because of lack of sensitivity or availability of antibody reagents.

In the absence of immunoreactivity of tissue amyloid for λ or κ light chain, evidence for AL disease, the most common type of amyloidosis, is provided by demonstration of a monoclonal Ig protein in the blood or urine or clonal plasma cells in the bone marrow. Because the quantity of the circulating monoclonal protein is lower in AL amyloidosis than in multiple myeloma, immunofixation electrophoresis rather than simple protein electrophoresis often is required for detection of the monoclonal protein. Nephelometric quantification of free light chains in serum is useful in establishing the presence of a monoclonal protein as well as in following disease progression or response to treatment (11,12). It is important to recognize that in the setting of renal impairment, it is the ratio of the serum concentrations of the two light-chain isotypes rather than the absolute serum concentrations that is relevant, because free light chains are filtered by the kidney (13).

In addition to its use in assessing plasma cell clonality, a bone marrow biopsy is important for determining the plasma cell burden. The percentage of plasma cells usually is normal or only slightly increased in AL amyloidosis unless the disease occurs in conjunction with multiple myeloma. Because of the frequency of clinically unimportant monoclonal gammopathies in elderly patients, the presence of a monoclonal gammopathy should not lead to the conclusion that the amyloid is of the light-chain variety unless there is immunohistochemical evidence of light chains in the amyloid deposits or there has been a thorough evaluation for other types of amyloidosis (14–16).

AA disease usually is suspected when amyloidosis occurs in the setting of an inflammatory disease such as rheumatoid arthritis, inflammatory bowel disease, FMF or other periodic fever syndromes, bronchiectasis, or chronic osteomyelitis (17). The underlying disease usually is longstanding, and active inflammation typically is present when amyloidosis becomes evident. Some of the predisposing diseases, such as rheumatoid arthritis, are very prevalent in the adult population; therefore,

Table 1. Types of systemic amyloidosis

Disease	Precursor Protein	Amyloid Protein	Organ Involvement
AL amyloidosis	Monoclonal Ig light chain	AL	Kidney, heart, liver, gastrointestinal tract, spleen, nervous system, soft tissue, thyroid, adrenal gland
AH amyloidosis	Monoclonal Ig heavy chain	AH	Extremely rare; kidney involvement predominates in the small number of reported cases
AA amyloidosis	Serum amyloid A (SAA)	AA	Kidney, liver, gastrointestinal tract, spleen, autonomic nervous system, thyroid
Transthyretin amyloidosis (hereditary)	Transthyretin	ATTR	Peripheral nervous system, heart, vitreous opacities; kidney involvement is not typical
Fibrinogen A α amyloidosis (hereditary)	Fibrinogen A α chain	AFib	Kidney, liver, spleen; hypertension is common; kidney involvement is predominantly glomerular
Apolipoprotein AI amyloidosis (hereditary)	Apolipoprotein AI	AApoAI	Kidney (with predominant medullary deposition), liver, heart, skin, larynx
Apolipoprotein AII amyloidosis (hereditary)	Apolipoprotein AII	AApoAII	Kidney
Lysozyme amyloidosis (hereditary)	Lysozyme	ALys	Kidney, liver, gastrointestinal tract, spleen, lymph nodes, lung, thyroid, salivary glands
Gelsolin amyloidosis (hereditary)	Gelsolin	AGel	Cranial nerves, lattice corneal dystrophy
Cerebral amyloid angiopathy (hereditary)	Cystatin C	ACys	Cerebral vessels
Senile systemic amyloidosis	Transthyretin (wild type)	ATTR	Heart, soft tissue
Dialysis-related amyloidosis	β 2-Microglobulin	A β 2M	Osteoarticular tissue; less common sites are gastrointestinal tract, blood vessels, heart

immunohistochemical demonstration of AA protein in tissue amyloid or a careful evaluation for other types of amyloidosis should be performed before concluding that the type of amyloidosis is AA.

A hereditary form of amyloidosis may be suspected if there is a history of disease in other family members, but because the disease is underdiagnosed and because there is variable penetrance for some of the familial amyloidoses, a family history often is absent. The presence of a TTR variant can be identified by isoelectric focusing of the serum. Wild-type and variant forms of the protein will have distinctive migration patterns, and the specific TTR gene mutation can be determined subsequently by DNA sequencing. For identification of other forms of hereditary amyloidosis, DNA sequencing of exons of interest or mass spectrometry of known amyloidogenic proteins can be performed. Isolated glomerular involvement on kidney biopsy with no amyloid in the tubules, interstitium, or vessels has been found to be characteristic of fibrinogen A α amyloidosis, and this histologic pattern should raise suspicion for fibrinogen A α disease (14).

Renal Pathology

Because the kidney frequently is affected in AL, AA, and several of the familial amyloidoses, a kidney biopsy often is the method by which the disease is identified (Figure 2). Concern sometimes is raised about the risk for procedure-related bleeding as a result of vascular fragility in individuals with amyloidosis; however, there is little evidence that rates of bleeding after kidney biopsy actually are higher in these patients. Amyloid can be found anywhere in the kidney, but glomerular deposition typically predominates. By light microscopy, glomerular amyloid appears as amorphous material in the mesangium and capillary loops. Substantial mesangial deposition can produce nodules that resemble lesions of diabetic nephropathy or light-chain deposition disease (LCDD) (18). However, in amyloidosis, because the nodules are composed of amyloid protein rather than extracellular matrix, periodic acid-Schiff (PAS) staining is weak. Amyloid deposition in the tubulointerstitium produces tubular atrophy and interstitial fibrosis, and in a small proportion of patients, glomerular deposition is scant or

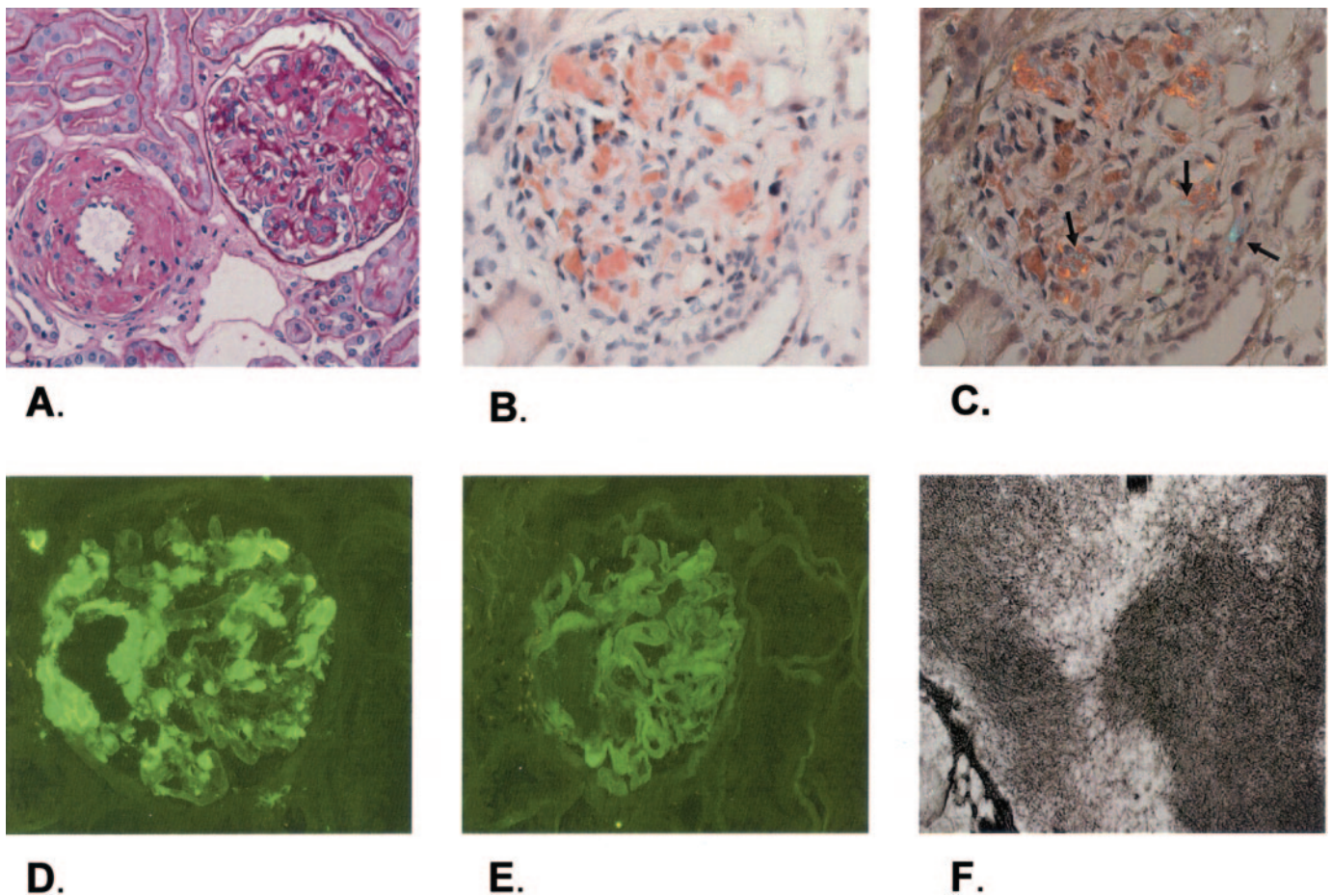

Figure 2. Kidney biopsy from a patient with Ig light chain (AL) amyloidosis and a monoclonal IgG λ protein in the serum and urine. (A) The mesangium of the glomerulus is expanded by amorphous, weakly periodic acid-Schiff–positive material that produced an early nodular appearance. This material is also evident in the vessel wall. (B) Amyloid stained with Congo red dye appears orange-red under nonpolarized light. (C) Under polarized light, the Congo red–stained material produces the amyloid-defining apple-green birefringence (indicated by arrows), which is subtle in this image because of the relative positions of the polarizing filters and the tissue. (D) Immunofluorescence shows strong reactivity for λ light chains. (E) Reactivity for κ light chains is weak. (F) Randomly arrayed fibrils with a diameter of approximately 10 nm are evident by electron microscopy. Images courtesy of Helmut Rennke, MD.

absent and the amyloid is confined to the tubulointerstitium or vasculature. Irrespective of the distribution of amyloid, Congo red staining produces the disease-defining birefringence under polarized light.

Immunofluorescence or immunohistochemical studies are negative for intact Ig, complement, and fibrin but, in AL disease, often will reveal Ig light chain. Because the amyloidogenic light chain is produced by clonal plasma cells, reactivity should be restricted to a single light chain isotype, although there often is some degree of background staining for light chains in general, as well as for albumin. In contrast to multiple myeloma, the monoclonal protein in AL amyloidosis more often is of the λ than the κ isotype. It is important to be aware that the absence of reactivity for either λ or κ light chain does not rule out AL disease. Commercially available reagents do not always detect amyloidogenic light chains because of conformational change or fragmentation that masks or eliminates the relevant epitopes (19). In contrast, AA amyloid usually is detected with available

antibodies against AA protein. Loss of Congo red staining after treatment with potassium permanganate is a property of AA amyloid that can distinguish it from other types (20), but this technique is not as reliable as immunoreactivity with anti-AA antibodies that currently are available.

By electron microscopy, amyloid appears as nonbranching fibrils with a diameter of 8 to 10 nm. The fibrils are randomly arrayed without a specific orientation in the mesangium, basement membranes, interstitium, and vessels. Immunoelectron microscopy can be used to determine the type of amyloid, but its availability is confined to research laboratories. The size of the fibrils differentiates amyloidosis from other renal diseases with organized Ig deposits (21–23). The fibrils of fibrillary glomerulonephritis and the microtubules of immunotactoid glomerulopathy usually have diameters of 15 to 20 and 30 to 60 nm, respectively. The fibrils of fibrillary glomerulonephritis, like those of amyloid, are randomly arrayed, whereas the microtubules of immunotactoid glomerulopathy have an ordered,

parallel orientation. The electron micrographic appearance of amyloid fibrils is sufficiently characteristic that, if present, the diagnosis of amyloidosis should continue to be considered even when Congo red staining is negative.

AL amyloidosis that involves the kidney differs histologically from other monoclonal Ig light-chain disorders (24). In LCDD, Congo red–negative deposits are distributed relatively uniformly in a granular pattern along the glomerular and tubular basement membranes. Immunoreactivity with anti- λ or anti- κ light-chain antibody usually is positive probably because the light-chain epitopes are maintained to a greater extent in LCDD than in AL amyloidosis. In LCDD, the κ light-chain isotype is more common than the λ isotype, and compared with AL amyloidosis, there usually is less background staining with antibodies that are directed against the nonpathologic light-chain isotypes or albumin. In LCDD, the deposition of light chains stimulates production of collagen and other extracellular matrix components; as a result, PAS staining is much more intense than in amyloidosis. In cast nephropathy, also referred to as myeloma kidney, light chains form intratubular casts. In contrast to hyaline casts, the light-chain casts are PAS negative, they are highly refractile, and they often appear lamellated and fractured. Inflammatory cell infiltration and, in some cases, granuloma formation often are present in the interstitium that surrounds the affected tubules. Whereas AL amyloidosis and LCDD both occur either in conjunction with multiple myeloma or in its absence, cast nephropathy rarely occurs in the absence of multiple myeloma. Most biopsies from individuals with monoclonal light-chain–associated renal disease reveal a single manifestation of the light-chain disease; however, there are well-documented cases in which combinations of amyloid, LCDD, and cast nephropathy are present together (25).

Clinicopathologic Correlates

Proteinuria is present in the majority of individuals with renal amyloidosis and ranges from subnephrotic to massive with urinary protein excretion rates as high as 20 to 30 g/d. The urinary protein is composed mostly of albumin, and the proteinuria usually is accompanied by other components of the nephrotic syndrome. Hypoalbuminemia can be profound, and edema often is severe and refractory to diuretics. The multisystem nature of systemic amyloidosis can contribute to the difficulty of managing fluid retention, particularly in AL amyloidosis, since cardiac and autonomic nervous system involvement can cause hemodynamic fragility that limits the effectiveness or tolerability of diuretics. When amyloid is confined to the tubulointerstitium or vasculature, proteinuria is minimal and reduced GFR is the principal clinical manifestation. Renal impairment tends to progress less rapidly when tubulointerstitial rather than glomerular deposition predominates. Vascular involvement often is accompanied by hypertension, an otherwise uncommon feature of amyloidosis.

An unusual but well-documented manifestation of renal amyloidosis is nephrogenic diabetes insipidus caused by amyloid deposition in the peri-collecting duct tissue (26,27). In fact, early evidence for the role of the collecting ducts in the urinary concentrating mechanism of the kidneys was provided by post-

mortem dissection of the kidneys from a patient with amyloidosis and vasopressin-unresponsive diabetes insipidus. The amyloid deposits in that patient were confined almost exclusively to the tissue surrounding the medullary collecting ducts (26). Another extraglomerular manifestation of renal amyloidosis is Fanconi's syndrome, reflecting injury to proximal tubular cells by filtered light chains (28). Amyloid deposits that are isolated to the renal medulla is a feature in most patients with apoAI familial amyloidosis (29–31) and has been described in some individuals with AA amyloidosis (32). Medullary-limited disease can elude pathologic diagnosis if the biopsy specimen consists only of renal cortex.

Like other infiltrative diseases, amyloidosis can cause enlargement of the kidneys. However, in most patients, the kidneys seem to be of normal size by imaging studies, and the absence of enlarged kidneys should not decrease suspicion for the disease during diagnostic evaluation.

Clear relationships between the extent of amyloid deposition evident by kidney biopsy and severity of clinical manifestations have not been demonstrated. Urinary protein excretion or rate of GFR decline cannot be predicted on the basis of biopsy findings. Whether this lack of clinicopathologic correlation reflects sampling bias or pathogenic mechanisms is not clear.

Determinants of Renal Deposition of Amyloid

The factors that determine the organ distribution of amyloid deposits are complex and not well understood. The kidney is a frequent site of amyloid deposition in AL, AA, fibrinogen, lysozyme, apoAII, and, to a lesser extent, apoAI disease. In contrast, TTR amyloidosis typically does not involve the kidney. In AL amyloidosis, disease can be restricted to a single tissue type in one individual and involve as many as five to six organ systems in another individual. This marked heterogeneity in tissue distribution probably reflects the variety of light-chain sequences that are amyloidogenic. Small differences in amino acid sequence of an amyloidogenic protein can alter its tissue tropism. For example, in familial TTR amyloidosis, individuals with an amino acid substitution of methionine for valine at position 30 (Val30Met) have predominant neuropathic involvement, whereas cardiomyopathy is the major manifestation in individuals with the Val122Ile TTR variant (33). In apoAI amyloidosis, 12 different mutations that cause amyloidosis have been identified. It is interesting that the position of the mutation in the apoAI protein seems to be associated with the distribution of organ involvement. Mutations in the amino terminal portion of the protein are associated with kidney, liver, and occasionally heart involvement, whereas mutations in the carboxy terminal portion of the protein seem to be associated with heart, skin, and often laryngeal involvement (34). How the position of the mutation affects disease manifestations is not clear.

Efforts to identify light-chain features that are associated with kidney involvement in AL disease have led to the suggestion that specific uptake by mesangial cells might underlie the predominant kidney tropism of certain light chains, particularly those that are derived from the 6a V_{AVI} germline gene

(35–37). Uptake of the amyloidogenic protein by mesangial cells has been demonstrated for light chains but does not seem to be a uniform requirement for amyloid deposition in the kidney. Other factors that might promote or retard amyloid formation or deposition in the kidney include the negative charge and high glycosaminoglycan content of the glomerular basement membrane and the presence of certain proteases that could either render a protein amyloidogenic or affect stability of amyloid deposits. A large body of work suggests that glycosaminoglycans promote fibrillogenesis by stabilizing or inducing conformational changes in amyloidogenic precursors that favor fibril formation and by providing protection from proteolysis during fibril formation and after tissue deposition (38–42). Local pH can affect the relative stabilities of the abnormal and normal conformations of the precursor protein and thereby favor or retard fibrillogenesis. In addition, the function of the amyloidogenic protein might affect tissue targeting. For example, it has been suggested that because the kidney is the major site of HDL catabolism, apoAI, the major apolipoprotein of HDL, might be present in elevated concentrations in the kidney (31), increasing the likelihood of amyloid formation from amyloidogenic apoAI variants. The high urea content and acidic pH of the kidney medulla are potential amyloid-promoting factors that might underlie the restriction of apoAI amyloid to the medulla (31).

The importance of local tissue characteristics is illustrated by a report that described eight patients with Ig deposition disease that involved the heart (43). Four of the patients had light-chain amyloid deposits in one or more extracardiac tissues in addition to the non-amyloid Ig deposits in the myocardium, indicating that the amyloidogenic potential of this Ig protein was determined, at least in part, by the local environment.

How Does Amyloidosis Cause Renal Disease?

Disruption of tissue architecture by amyloid deposits had long been accepted as the underlying mechanism of organ dysfunction in the amyloidoses. A deleterious impact of amyloid on surrounding tissue is appreciated easily from histologic examination of kidneys that have extensive amyloid deposits. However, several observations suggest that amyloidogenic precursor proteins, folding intermediates, and protofilaments have toxicities that are independent of the amyloid deposits and that these toxicities contribute to the disease manifestations as well (Figure 3). Findings that support the latter mechanism include the lack of correlation between quantity of amyloid in tissue and organ dysfunction (44,45), *in vitro* demonstrations of direct toxicity of amyloidogenic precursor proteins on cultured cells or tissues (37,46–49), detection of amyloidogenic precursor proteins in tissue in the absence of amyloid (50), and rapid improvement in markers of organ dysfunction after treatment-induced reductions in precursor protein production (12,51). A recent study of a group of patients with AL amyloidosis-associated cardiac disease found that the serum concentrations of N-terminal natriuretic peptide type B (proBNP), a marker of cardiac dysfunction, decreased substantially after only three monthly cycles of anti-plasma cell therapy. The decreases in

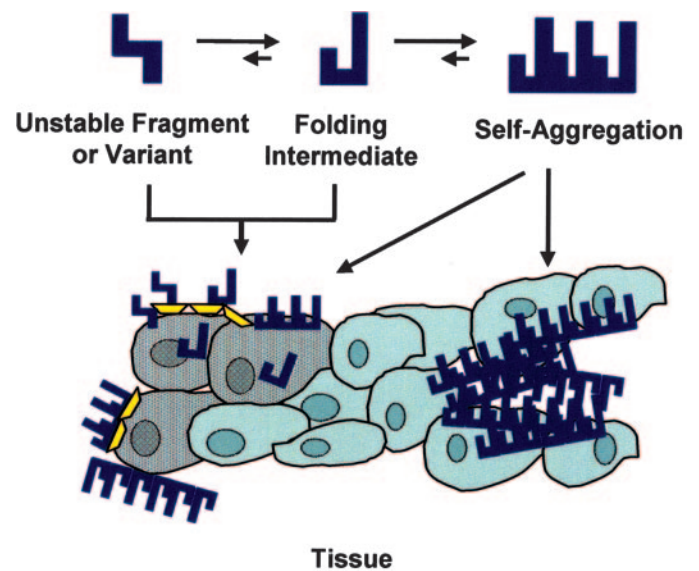

Figure 3. Two mechanisms of organ dysfunction in amyloidosis. The right side depicts the traditional view that amyloid fibrils accumulate in the extracellular space, causing physical disruption and malfunction of surrounding tissue. The left side depicts an alternative mechanism of direct cellular toxicity by amyloidogenic precursor proteins, folding intermediates, aggregates, or fibrils. This toxicity may be mediated through interactions with cell surface receptors or *via* entry into cells.

proBNP levels were concurrent with treatment-induced reductions in the concentrations of the circulating monoclonal light chains and, in most cases, were not accompanied by a reduction in cardiac wall thickness. The rapid improvement in proBNP, occurring too early to be attributable to regression of existing amyloid deposits, suggests that the amyloidogenic light chains are responsible, at least in part, for AL amyloidosis-associated cardiac dysfunction (12).

In amyloidosis-associated renal disease, indirect support for a role of the amyloidogenic precursors in disease manifestations comes from several observations. Proteinuria decreases rapidly after treatment that eliminates or markedly reduces production of the amyloidogenic precursor protein. In AL disease, this observation has been made after high-dose chemotherapy that eliminates the clonal plasma cells that produce the monoclonal amyloidogenic light chain (51,52) and in AA disease, when the underlying inflammatory disease becomes quiescent (53–55). Similar to the proBNP response in cardiac amyloidosis, the reduction in proteinuria occurs in many patients before substantial degradation of existing amyloid deposits would be expected to occur (2). Indeed, in small series of patients with AL amyloidosis who underwent serial kidney biopsies, the extent of amyloid deposition seemed to be similar in biopsies that were performed before treatment and after treatment-induced resolution of proteinuria (56,57). A lack of biopsy improvement after proteinuria resolution in AA amyloidosis also has been reported (58). Also consistent with a functional effect of amyloidogenic precursor proteins are *in vitro* demonstrations of specific phenotypic changes in cultured

mesangial cells that are exposed to amyloidogenic light chains, changes that are not seen when the cells are exposed to non-amyloidogenic light chains (37).

Treatment Approaches and Impact on the Kidney

Ongoing amyloid deposition in the kidney is associated with progressive deterioration in renal function. In a group of patients who had AL amyloidosis and kidney involvement followed in the 1980s, progression to ESRD occurred at a median of only 14 mo after diagnosis (3). Overall, renal deterioration probably is most rapid in AL amyloidosis; however, the rate of progression varies considerably within all types of amyloidosis and probably reflects, at least to some extent, the rapidity of production of the amyloidogenic precursor protein. Hemodynamic alterations that result from severe nephrotic syndrome, autonomic dysfunction, or heart failure often underlie abrupt changes in kidney function and contribute to the fragility in renal function that frequently is present in this disease. The sections that follow review the treatment approaches for several types of amyloidosis with an emphasis on the impact of treatment on the kidney. Most of the detailed information about renal response to treatment comes from experience with AL amyloidosis.

AL Amyloidosis

The goal of current treatment approaches for AL amyloidosis is to eradicate the clonal plasma cells that produce the amyloidogenic light chain. The prognosis of AL amyloidosis has improved substantially during the past decade with the increasing use of aggressive anti-plasma cell treatment. Several chemotherapeutic regimens have been evaluated, and high-dose intravenous melphalan followed by autologous stem cell transplantation to support bone marrow recovery (HDM/SCT) has emerged as the most likely to eliminate the clonal plasma cells (5,59,60). Experience from several treatment centers has suggested that 25 to 50% of patients who undergo such treatment have complete hematologic responses, meaning that there is no evidence of ongoing production of the monoclonal light chain (5,61,62). In contrast, complete hematologic responses are exceedingly rare with oral melphalan and prednisone administered in repeated cycles, an approach that was standard treatment until relatively recently (63,64).

As depicted in Figure 4, attainment of a complete hematologic response after HDM/SCT is associated with improved survival. In addition to prolonging survival, elimination of the amyloidogenic light chain is associated with improvements in the function of affected organs. The impact of HDM/SCT on AL amyloidosis-associated kidney disease illustrates the association between hematologic response and organ function response (Figure 5). In a study of 65 patients with AL amyloidosis and kidney involvement, a renal response, defined as a 50% reduction in urinary protein excretion in the absence of 25% or greater decrease in creatinine clearance, had occurred by 12 mo after HDM/SCT in 36% of surviving patients. Among the patients who had a complete hematologic response, urinary protein excretion decreased from 9.6 to 1.6 g/d at 12 mo, and 71%



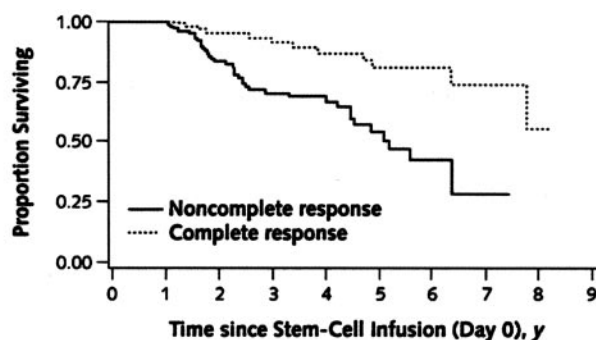

Patients, n									
Complete response	73	73	61	49	35	24	16	6	2
Noncomplete response	108	108	77	50	32	17	4	1	0

Figure 4. Survival after high-dose melphalan and autologous stem cell transplantation for AL amyloidosis. Median survival among 312 patients who initiated treatment was 4.6 yr. Among those who were able to be evaluated 1 yr after treatment, survival was better in the group that had a complete hematologic response than in those with persistent hematologic disease ($P < 0.001$). Reprinted from reference (5), with permission.

had a renal response. In contrast, among those with ongoing production of the monoclonal light chain, median urinary protein excretion was not different after treatment, and only 11% had a renal response (51). Creatinine clearance was maintained at $\geq 75\%$ of the pretreatment value at last follow-up (12 to 48 mo) in 90% of those with a hematologic response but only in 48% of those with persistent hematologic disease, most of whom had a partial hematologic response. Similar results were found several years later from the same institution after 114 patients with renal involvement had undergone HDM/SCT (5). Among patients with a hematologic remission, proteinuria reduction continues beyond 12 mo, and in a substantial proportion, it ultimately normalizes. The rate of hematologic relapse after HDM/SCT seems to be $<10\%$; however, an increase in proteinuria seems to be one of the early signs that monoclonal protein production has recurred (51). In an analysis of 58 patients who had kidney involvement and underwent HDM/SCT, Leung *et al.* (52) found an association between renal response and patient survival that was not fully attributable to the greater likelihood of hematologic remission among those with a renal response.

Substantial progress has been made in the treatment of AL amyloidosis, but treatment-associated toxicity remains a challenge. The treatment-associated mortality with HDM/SCT is 12 to 14% and may be higher in patients with heart involvement (5,65,66). This is substantially higher than the treatment-associated mortality that occurs when similar treatment is used for multiple myeloma, illustrating the impact that organ dysfunction has on the rate and the severity of treatment complications. The tolerability of the treatment is particularly difficult when there is severe cardiac involvement. Treatment complications occur not only after administration of the melphalan but also during the stem cell mobilization phase of treatment. Stem cell

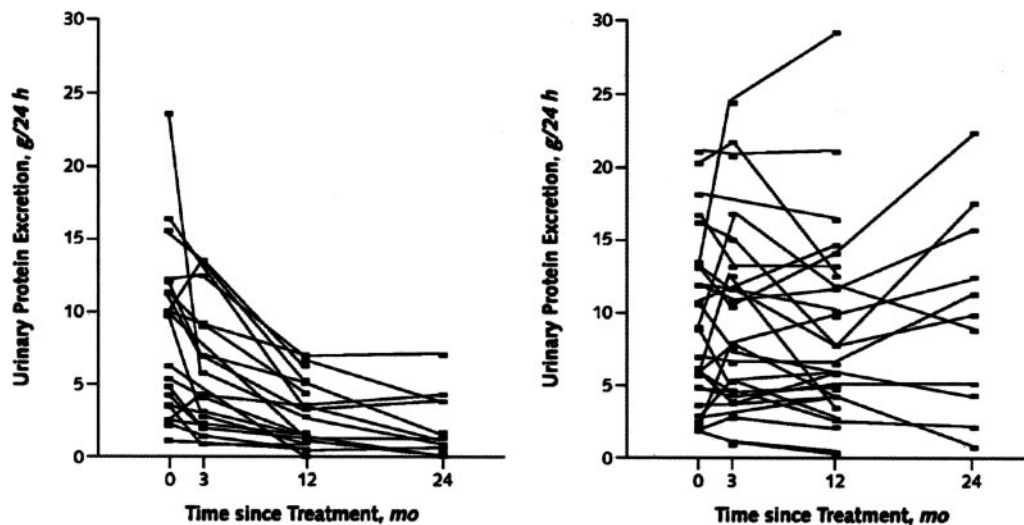

Figure 5. Reduction in proteinuria after treatment with high-dose melphalan and autologous stem cell transplant for AL amyloidosis. (Left) Patients who had a complete hematologic response. (Right) Patients with persistent hematologic disease. Reprinted from reference (51), with permission.

mobilization requires administration of high dosages of growth factors, typically granulocyte colony-stimulating factor, and this can be complicated by fluid retention that can be severe and difficult to treat, particularly in patients with nephrotic syndrome, heart failure, or autonomic nervous system dysfunction. Splenic rupture after granulocyte colony-stimulating factor administration is a rare, life-threatening complication that occurs predominantly in patients with substantial splenic amyloid (67). The risk for bleeding during periods of thrombocytopenia is increased when there is extensive amyloid deposition in the gastrointestinal tract or amyloidosis-associated factor X deficiency (68–70). Infections during periods of neutropenia probably occur at similar frequency in patients with amyloidosis as in other patients who undergo myeloablative therapy but they are less well tolerated in the former as a result of organ dysfunction.

Studies from two different centers found that acute renal failure (ARF) occurred as a complication of HDM/SCT in approximately 20% of patients with AL amyloidosis (71,72). In the first of these studies, dialysis was required in one fourth of the cases of ARF, which was 5% of the entire cohort of 173 treated patients. Among those who required dialysis, renal recovery occurred in 44%, a rate similar to that of the entire group of patients with ARF (46%). The development of ARF was associated with decreased 90-d survival, but long-term survival did not differ between patients who had ARF and those who did not (71). ARF was more likely to develop in patients with impaired renal function, heavy proteinuria, or cardiac involvement before treatment; among those who received the highest dosage of melphalan (200 mg/m²); and among those with bacteremia during the peritransplantation period. ARF occurred during all phases of treatment (during stem cell mobilization, after melphalan administration, and after neutrophil engraftment). The causes were varied, but hemodynamic compromise was the most frequent identified cause or contributing factor. In the study by Leung *et al.* (72), dialysis was required in

a greater proportion of patients (13.8% of 80 treated patients), and only one of those who required dialysis had renal recovery. Eight of the 11 dialysis-dependent patients died, and most of the deaths were within the first few weeks after dialysis was initiated (72). On the basis of the findings of these studies, as well as ongoing experience with larger numbers of patients, it is appropriate to anticipate a need for dialysis during the peritransplantation period when the serum creatinine concentration is 3 mg/dl or greater before treatment with HDM/SCT.

Eligibility criteria for HDM/SCT vary among centers and are evolving as experience accumulates. Cardiac function, autonomic nervous system function, and performance status are important factors for determining both eligibility for HDM/SCT and the dosage of melphalan administered (5,65). Specific eligibility criteria at one center include left ventricular ejection fraction >40%, room air oxygenation saturation >95%, supine systolic BP >90 mmHg, and Southwestern Oncology Group Performance Status ≤2 (5).

Regimens that are less intensive than HDM/SCT are being used when the toxicity risk with HDM/SCT is prohibitive. Impressive results have been reported in such patients with the combination of oral melphalan and high-dose dexamethasone. In a study of 46 patients who were ineligible for HDM/SCT, 31 (67%) had a partial hematologic response and 15 (33%) had a complete hematologic response (73). Other approaches that are being used in high-risk patients include thalidomide or lenalidomide, related drugs with immunomodulatory and antiangiogenic effects and activity against plasma cells. These agents, often administered in conjunction with steroids, are being investigated not only as primary therapy but also as salvage therapy when the response to high-dose melphalan is inadequate (74–76).

AA Amyloidosis

The current treatment approach for AA amyloidosis is to treat the underlying inflammatory disease and thereby reduce

production of SAA. In FMF, a disease that is associated with a high rate of AA amyloidosis, life-long treatment with colchicine to inhibit FMF-associated inflammation prevents the development of amyloidosis in many patients (77). Once amyloidosis occurs, whether secondary to FMF or to other inflammatory diseases, suppression of inflammation can result in reduction in the clinical manifestations of amyloidosis and improved survival (78). Marked reductions in proteinuria have been reported in individuals with AA amyloidosis-associated kidney disease from a variety of underlying inflammatory conditions after treatment with cytotoxic agents or TNF antagonists (53–55,79). These functional improvements are presumed to be due to suppression of SAA production and resultant reduction in AA amyloid formation. However, as the authors of some of these reports suggested, it is possible that these agents also have additional anti-amyloid effects through suppression of cytokine production or by altering the expression of specific mediators of amyloid fibril-induced cellular toxicity. For example, it has been proposed that anti-TNF therapies, by inhibiting the expression of receptors for advanced glycation end products (RAGE), might reduce interactions between AA fibrils and RAGE (46) and thereby prevent, at least in part, AA-mediated cell toxicity (79).

In many individuals with AA amyloidosis, adequate suppression of SAA production is not possible. Fibrillogenesis inhibition using small molecules that have structural similarity to glycosaminoglycan (GAG) moieties is an alternative treatment approach that is under investigation in AA amyloidosis as well as in Alzheimer's disease (80–82). By interfering with interactions between GAGs and amyloid proteins, such agents would be expected to reduce new amyloid formation and decrease the stability of existing amyloid deposits. A phase II/III multicenter trial of eprodisate, a negatively charged sulfonated molecule with *in vivo* activity against experimentally induced AA amyloidosis, was completed recently. The full study results should be published in the near future. Because of the universal presence of GAGs in amyloid deposits, this approach should have applicability to other types of amyloidosis.

Hereditary Amyloidoses

Orthotopic liver transplantation has been performed in >660 individuals with TTR amyloidosis and is considered the definitive treatment for the disease (83). The abnormal amyloidogenic TTR variant disappears from the circulation after the liver, the site of TTR synthesis, is removed and replaced with a liver that expresses only wild-type TTR. Unfortunately, amyloid deposition sometimes persists because wild-type TTR can deposit as amyloid at sites of preexisting amyloid deposits (84). Nonetheless, disease progression usually is slowed, and in many patients, clinical manifestations improve after liver transplantation (85–87). There is substantially less experience using liver transplantation for fibrinogen A α amyloidosis, a disease that is more likely than TTR amyloidosis to involve the kidney. Case reports describe individuals who had fibrinogen A α disease and underwent combined liver and kidney transplantation (88–90). Outcomes were considered satisfactory without evidence of amyloid in the transplanted organs 2 to 6 yr later.

Liver transplantation is not appropriate for lysozyme amyloidosis because lysozyme is synthesized by polymorphonuclear cells and macrophages. Because apoAI is synthesized by the intestine in addition to the liver, amyloid formation would be anticipated to continue after liver transplantation although perhaps at a slower rate (91).

The renal response to orthotopic liver transplant was evaluated in a small series of patients with TTR amyloidosis and kidney involvement (45). Proteinuria did not change significantly in these patients, but serum creatinine levels remained relatively stable over several years. Although these patients had histologically evident renal amyloid, the clinical manifestations were mild before liver transplantation, limiting generalization of the findings to patients with more pronounced kidney manifestations.

Amyloidosis-Associated ESRD

A study that described the outcomes of a large cohort of patients with amyloidosis-associated dialysis dependence found that the median survival after initiation of dialysis was 8.5 mo (3). Most of the patients died as a result of progression of extrarenal disease, in particular, cardiac amyloidosis, or as a result of malnutrition. This study was published in the early 1990s and reported on patients who were followed during the decade before that. With the advances in the treatment of amyloidosis that have occurred during the past 10 to 15 yr, it is likely that the prognosis for patients with amyloidosis-associated ESRD is better now than it was at the time that study was published.

Dialysis dependence, in and of itself, should not preclude aggressive treatment that aims to reduce ongoing amyloid production. Concern has been expressed about the appropriateness of offering HDM/SCT to dialysis-dependent patients with AL amyloidosis because of treatment-associated toxicities (92). However, experience with treating selected patients with HDM/SCT suggests that both the hematologic response rate and treatment-associated mortality are similar in dialysis-dependent patients compared with the overall population of patients who undergo this treatment (93). Other treatment toxicities also seem to be similar for dialysis-dependent patients with the exception that mucositis is more severe and blood product requirements are greater during the period before stem cell engraftment. The attainment of a complete hematologic response has enabled subsequent kidney transplantation in some of these patients (93).

Performing kidney transplantation before treatment with HDM/SCT has been proposed as an alternative to treating dialysis-dependent patients (94). The rationale for this approach is that adequate kidney function might reduce treatment-associated toxicities and increase the likelihood of a complete hematologic response by allowing higher dosages of melphalan to be administered. However, given that the hematologic response rates seem to be similar among dialysis-dependent patients and those with preserved kidney function (93), it may not be justified to expose a renal allograft to the risk for treatment-associated injury and possibly to a risk for acute rejection during immunologic reconstitution if HDM/SCT can

be performed at a center with experience with treating dialysis-dependent patients.

Most of the published experience with kidney transplantation in amyloidosis-associated ESRD is in patients with AA amyloidosis. The patient and allograft survivals vary substantially in these series, with outcomes that were worse (95) as well as outcomes that were similar (96,97) compared with the general renal transplant population. Recurrence of AA amyloidosis in the allograft occurred in 71% in one series (98). Because of the efficacy of colchicine in preventing AA amyloidosis in FMF, recurrence in the allograft should be avoidable in this subset of patients. In addition, because of the low rate of hematologic relapse in AL amyloidosis, kidney transplantation is a good option for patients who attain a complete hematologic response and do not have significant extrarenal disease. The appropriateness of kidney transplantation is more difficult to determine when there is ongoing production of the amyloidogenic precursor protein. Proceeding with kidney transplantation might be reasonable if disease is limited to the kidney and if the progression to ESRD had occurred over many years rather than rapidly.

Regression of Amyloid Deposits

There is general consensus that amyloid deposits can regress over time *via* endogenous degradation. The rapidity of such degradation and the relationship between amyloid regression and functional improvements that occur after new amyloid production is halted are less clear. Scintigraphy with radiolabeled serum amyloid P (SAP), a protein that binds to all types of amyloid, is available in a limited number of centers as a noninvasive tool for monitoring disease status (99). Dramatic reductions in SAP uptake after treatments that eradicate amyloidogenic precursor proteins have been attributed to rapid regression of amyloid deposits (100). However, firm confirmation that either SAP scan improvements or rapid functional improvements reflect amyloid regression is lacking. An alternative possibility is that new amyloid binds SAP more avidly than does amyloid that has been incorporated into tissue for long periods. Similarly, new amyloid deposits might have a greater impact on organ function than do incorporated deposits. Therefore, improvements that occur rapidly after treatment may be due to elimination of new amyloid deposition and precursor proteins rather than to regression of existing amyloid deposits.

Emerging Treatment Strategies

Tremendous advances have been made during the past several years in elucidating the structure and the chemistry of amyloid proteins, the mechanisms of fibril formation and tissue deposition, and the processes involved in tissue injury. This increased understanding has been accompanied by progress in developing novel treatment approaches that are directed not only at the source of the precursor protein but also at each of the steps in the pathway from precursor protein production to amyloid degradation. Small molecules that stabilize precursor proteins in their native conformation and thereby prevent generation of the misfolded variants have been identified (101,102).

One such agent, the nonsteroidal anti-inflammatory drug diflunisal, maintains TTR as a homotetramer, a conformation that is thermodynamically more stable and thus less amyloidogenic than its monomeric counterpart (103). This strategy is being evaluated in a clinical trial for hereditary TTR amyloidosis. The use of small, sulfonated molecules that are designed to interfere with interactions between amyloid proteins and GAGs targets both amyloid fibril formation and tissue deposition (80). Fibrillogenesis also is being targeted with synthetic peptides that inhibit aggregation and with antibodies that are directed against amyloid fibrils (104,105). Enhancing amyloid mobilization from tissue by targeting components of amyloid deposits that protect fibrils from proteolysis is yet another strategy under development (106). Ultimately, one can envision multipronged approaches composed of treatments that are directed at several different targets.

Acknowledgments

Support for this work was provided by the Boston University Amyloid Research Fund. L.M.D. gratefully acknowledges the long-standing collaboration with the faculty, staff, and patients of the Boston University Amyloid Treatment and Research Program and is thankful to Dr. Helmut Rennke for providing the pathology images for this article. L.M.D. reports having received research funding and consultation fees from Neurochem, Inc., Laval, Canada.

References

1. Westermarck P, Benson MD, Buxbaum JN, Cohen AS, Frangione B, Ikeda S, Masters CL, Merlini G, Saraiva MJ, Sipe JD: Amyloid: Toward terminology clarification. Report from the Nomenclature Committee of the International Society of Amyloidosis. *Amyloid* 12: 1–4, 2005
2. Merlini G, Bellotti V: Molecular mechanisms of amyloidosis. *N Engl J Med* 349: 583–596, 2003
3. Gertz MA, Kyle RA, O'Fallon WM: Dialysis support of patients with primary systemic amyloidosis. A study of 211 patients. *Arch Intern Med* 152: 2245–2250, 1992
4. Kyle RA, Gertz MA: Primary systemic amyloidosis: Clinical and laboratory features in 474 cases. *Semin Hematol* 32: 45–59, 1995
5. Skinner M, Sancherawala V, Seldin DC, Dember LM, Falk RH, Berk JL, Anderson JJ, O'Hara C, Finn KT, Libbey CA, Wiesman J, Quillen K, Swan N, Wright DG: High-dose melphalan and autologous stem-cell transplantation in patients with AL amyloidosis: An 8-year study. *Ann Intern Med* 140: 85–93, 2004
6. Obici L, Perfetti V, Palladini G, Moratti R, Merlini G: Clinical aspects of systemic amyloid diseases. *Biochim Biophys Acta* 1753: 11–22, 2005
7. Falk RH, Comenzo RL, Skinner M: The systemic amyloidoses. *N Engl J Med* 337: 898–909, 1997
8. Libbey CA, Skinner M, Cohen AS: Use of abdominal fat tissue aspirate in the diagnosis of systemic amyloidosis. *Arch Intern Med* 143: 1549–1552, 1983
9. Hetzel GR, Uhlig K, Mondry A, Helmchen U, Grabensee B: AL-amyloidosis of the kidney initially presenting as minimal change glomerulonephritis. *Am J Kidney Dis* 36: 630–635, 2000
10. Balal M, Paydas S, Seyrek N, Karayaylali I, Gonlusen G:

- Other glomerular pathologies in three patients with diabetes mellitus. *Ren Fail* 26: 185–188, 2004
11. Lachmann HJ, Gallimore R, Gillmore JD, Carr-Smith HD, Bradwell AR, Pepys MB, Hawkins PN: Outcome in systemic AL amyloidosis in relation to changes in concentration of circulating free immunoglobulin light chains following chemotherapy. *Br J Haematol* 122: 78–84, 2003
 12. Palladini G, Lavatelli F, Russo P, Perlini S, Perfetti V, Bosoni T, Obici L, Bradwell AR, D'Eril GM, Fogari R, Moratti R, Merlini G: Circulating amyloidogenic free light chains and serum N-terminal natriuretic peptide type B decrease simultaneously in association with improvement of survival in AL. *Blood* 107: 3854–3858, 2006
 13. Akar H, Seldin DC, Magnani B, O'Hara C, Berk JL, Schoonmaker C, Cabral H, Dember LM, Sancherawala V, Connors LH, Falk RH, Skinner M: Quantitative serum free light chain assay in the diagnostic evaluation of AL amyloidosis. *Amyloid* 12: 210–215, 2005
 14. Lachmann HJ, Booth DR, Booth SE, Bybee A, Gilbertson JA, Gillmore JD, Pepys MB, Hawkins PN: Misdiagnosis of hereditary amyloidosis as AL (primary) amyloidosis. *N Engl J Med* 346: 1786–1791, 2002
 15. Comenzo RL, Zhou P, Fleisher M, Clark B, Teruya-Feldstein J: Seeking confidence in the diagnosis of systemic AL (Ig light-chain) amyloidosis: Patients can have both monoclonal gammopathies and hereditary amyloid proteins. *Blood* 107: 3489–3491, 2006
 16. Kyle RA, Therneau TM, Rajkumar SV, Larson DR, Plevak MF, Offord JR, Dispenzieri A, Katzmann JA, Melton LJ 3rd: Prevalence of monoclonal gammopathy of undetermined significance. *N Engl J Med* 354: 1362–1369, 2006
 17. Gertz MA, Kyle RA: Secondary systemic amyloidosis: Response and survival in 64 patients. *Medicine (Baltimore)* 70: 246–256, 1991
 18. Nakamoto Y, Hamanaka S, Akihama T, Miura AB, Uesaka Y: Renal involvement patterns of amyloid nephropathy: A comparison with diabetic nephropathy. *Clin Nephrol* 22: 188–194, 1984
 19. Novak L, Cook WJ, Herrera GA, Sanders PW: AL-amyloidosis is underdiagnosed in renal biopsies. *Nephrol Dial Transplant* 19: 3050–3053, 2004
 20. Looi LM: An investigation of the protein components of amyloid using immunoperoxidase and permanganate methods on tissue sections. *Pathology* 18: 137–140, 1986
 21. Fogo A, Qureshi N, Horn RG: Morphologic and clinical features of fibrillary glomerulonephritis versus immunotactoid glomerulopathy. *Am J Kidney Dis* 22: 367–377, 1993
 22. Bridoux F, Hugue V, Coldefy O, Goujon JM, Bauwens M, Sechet A, Preud'Homme JL, Touchard G: Fibrillary glomerulonephritis and immunotactoid (microtubular) glomerulopathy are associated with distinct immunologic features. *Kidney Int* 62: 1764–1775, 2002
 23. Rosenstock JL, Markowitz GS, Valeri AM, Sacchi G, Appel GB, D'Agati VD: Fibrillary and immunotactoid glomerulonephritis: Distinct entities with different clinical and pathologic features. *Kidney Int* 63: 1450–1461, 2003
 24. Markowitz GS: Dysproteinemia and the kidney. *Adv Anat Pathol* 11: 49–63, 2004
 25. Christou L, Hatzimichael EC, Sotsiou-Candila F, Siamopoulos K, Bourantas KL: A patient with multiple myeloma, amyloidosis and light-chain deposition disease in kidneys with a long survival. *Acta Haematol* 101: 202–205, 1999
 26. Carone FA, Epstein FH: Nephrogenic diabetes insipidus caused by amyloid disease. Evidence in man of the role of the collecting ducts in concentrating urine. *Am J Med* 29: 539–544, 1960
 27. Asmundsson P, Snaedal J: Persistent water diuresis in renal amyloidosis. A case report. *Scand J Urol Nephrol* 15: 77–79, 1981
 28. Rikitake O, Sakemi T, Yoshikawa Y, Nagano Y, Watanabe T: Adult Fanconi syndrome in primary amyloidosis with lambda light-chain proteinuria. *Jpn J Med* 28: 523–526, 1989
 29. Vigushin DM, Gough J, Allan D, Alguacil A, Penner B, Pettigrew NM, Quinonez G, Bernstein K, Booth SE, Booth DR, et al.: Familial nephropathic systemic amyloidosis caused by apolipoprotein AI variant Arg26. *Q J Med* 87: 149–154, 1994
 30. Booth DR, Tan SY, Booth SE, Tennent GA, Hutchinson WL, Hsuan JJ, Totty NF, Truong O, Soutar AK, Hawkins PN, Bruguera M, Caballeria J, Sole M, Campistol JM, Pepys MB: Hereditary hepatic and systemic amyloidosis caused by a new deletion/insertion mutation in the apolipoprotein AI gene. *J Clin Invest* 97: 2714–2721, 1996
 31. Gregorini G, Izzi C, Obici L, Tardanico R, Rocken C, Viola BF, Capistrano M, Donadei S, Biasi L, Scalvini T, Merlini G, Scolari F: Renal apolipoprotein A-I amyloidosis: A rare and usually ignored cause of hereditary tubulointerstitial nephritis. *J Am Soc Nephrol* 16: 3680–3686, 2005
 32. Westermark P, Sletten K, Eriksson M: Morphologic and chemical variation of the kidney lesions in amyloidosis secondary to rheumatoid arthritis. *Lab Invest* 41: 427–431, 1979
 33. Jacobson DR, Pastore RD, Yaghoubian R, Kane I, Gallo G, Buck FS, Buxbaum JN: Variant-sequence transthyretin (isoleucine 122) in late-onset cardiac amyloidosis in black Americans. *N Engl J Med* 336: 466–473, 1997
 34. Benson MD: Ostertag revisited: The inherited systemic amyloidoses without neuropathy. *Amyloid* 12: 75–87, 2005
 35. Comenzo RL, Zhang Y, Martinez C, Osman K, Herrera GA: The tropism of organ involvement in primary systemic amyloidosis: Contributions of Ig V(L) germ line gene use and clonal plasma cell burden. *Blood* 98: 714–720, 2001
 36. Teng J, Russell WJ, Gu X, Cardelli J, Jones ML, Herrera GA: Different types of glomerulopathic light chains interact with mesangial cells using a common receptor but exhibit different intracellular trafficking patterns. *Lab Invest* 84: 440–451, 2004
 37. Keeling J, Teng J, Herrera GA: AL-amyloidosis and light-chain deposition disease light chains induce divergent phenotypic transformations of human mesangial cells. *Lab Invest* 84: 1322–1338, 2004
 38. Scholefield Z, Yates EA, Wayne G, Amour A, McDowell W, Turnbull JE: Heparan sulfate regulates amyloid precursor protein processing by BACE1, the Alzheimer's beta-secretase. *J Cell Biol* 163: 97–107, 2003
 39. Yamaguchi I, Suda H, Tsuzuki N, Seto K, Seki M, Yamaguchi Y, Hasegawa K, Takahashi N, Yamamoto S, Gejyo F, Naiki H: Glycosaminoglycan and proteoglycan inhibit the depolymerization of beta2-microglobulin amyloid fibrils in vitro. *Kidney Int* 64: 1080–1088, 2003
 40. Zhu H, Yu J, Kindy MS: Inhibition of amyloidosis using low-molecular-weight heparins. *Mol Med* 7: 517–522, 2001
 41. Ancsin JB, Kisilevsky R: Serum amyloid A peptide inter-

- actions with glycosaminoglycans. Evaluation by affinity chromatography. *Methods Mol Biol* 171: 449–456, 2001
42. Stevens FJ, Kisilevsky R: Immunoglobulin light chains, glycosaminoglycans, and amyloid. *Cell Mol Life Sci* 57: 441–449, 2000
 43. Toor AA, Ramdane BA, Joseph J, Thomas M, O'Hara C, Barlogie B, Walker P, Joseph L: Cardiac nonamyloidotic immunoglobulin deposition disease. *Mod Pathol* 19: 233–237, 2006
 44. Lobato L, Beirao I, Guimaraes SM, Droz D, Guimaraes S, Grunfeld JP, Noel LH: Familial amyloid polyneuropathy type I (Portuguese): Distribution and characterization of renal amyloid deposits. *Am J Kidney Dis* 31: 940–946, 1998
 45. Snanoudj R, Durrbach A, Gauthier E, Adams D, Samuel D, Ferlicot S, Bedossa P, Prigent A, Bismuth H, Charpentier B: Changes in renal function in patients with familial amyloid polyneuropathy treated with orthotopic liver transplantation. *Nephrol Dial Transplant* 19: 1779–1785, 2004
 46. Yan SD, Zhu H, Zhu A, Golabek A, Du H, Roher A, Yu J, Soto C, Schmidt AM, Stern D, Kindy M: Receptor-dependent cell stress and amyloid accumulation in systemic amyloidosis. *Nat Med* 6: 643–651, 2000
 47. Sousa MM, Du Yan S, Fernandes R, Guimaraes A, Stern D, Saraiva MJ: Familial amyloid polyneuropathy: Receptor for advanced glycation end products-dependent triggering of neuronal inflammatory and apoptotic pathways. *J Neurosci* 21: 7576–7586, 2001
 48. Brenner DA, Jain M, Pimentel DR, Wang B, Connors LH, Skinner M, Apstein CS, Liao R: Human amyloidogenic light chains directly impair cardiomyocyte function through an increase in cellular oxidant stress. *Circ Res* 94: 1008–1010, 2004
 49. Liao R, Jain M, Teller P, Connors LH, Ngoy S, Skinner M, Falk RH, Apstein CS: Infusion of light chains from patients with cardiac amyloidosis causes diastolic dysfunction in isolated mouse hearts. *Circulation* 104: 1594–1597, 2001
 50. Sousa MM, Cardoso I, Fernandes R, Guimaraes A, Saraiva MJ: Deposition of transthyretin in early stages of familial amyloidotic polyneuropathy: Evidence for toxicity of non-fibrillar aggregates. *Am J Pathol* 159: 1993–2000, 2001
 51. Dember LM, Sanchowala V, Seldin DC, Wright DG, LaValley M, Berk JL, Falk RH, Skinner M: Effect of dose-intensive intravenous melphalan and autologous blood stem-cell transplantation on al amyloidosis-associated renal disease. *Ann Intern Med* 134: 746–753, 2001
 52. Leung N, Dispenziera A, Fervenza FC, Lacy MQ, Villicana R, Cavalcante JL, Gertz MA: Renal response after high-dose melphalan and stem cell transplantation is a favorable marker in patients with primary systemic amyloidosis. *Am J Kidney Dis* 46: 270–277, 2005
 53. Elkayam O, Hawkins PN, Lachmann H, Yaron M, Caspi D: Rapid and complete resolution of proteinuria due to renal amyloidosis in a patient with rheumatoid arthritis treated with infliximab. *Arthritis Rheum* 46: 2571–2573, 2002
 54. Mpofo S, Teh LS, Smith PJ, Moots RJ, Hawkins PN: Cytostatic therapy for AA amyloidosis complicating psoriatic spondyloarthropathy. *Rheumatology (Oxford)* 42: 362–366, 2003
 55. Ravindran J, Shenker N, Bhalla AK, Lachmann H, Hawkins P: Case report: Response in proteinuria due to AA amyloidosis but not Felty's syndrome in a patient with rheumatoid arthritis treated with TNF-alpha blockade. *Rheumatology (Oxford)* 43: 669–672, 2004
 56. Kyle RA, Wagoner RD, Holley KE: Primary systemic amyloidosis: Resolution of the nephrotic syndrome with melphalan and prednisone. *Arch Intern Med* 142: 1445–1447, 1982
 57. Zeier M, Perz J, Linke RP, Donini U, Waldherr R, Andrassy K, Ho AD, Goldschmidt H: No regression of renal AL amyloid in monoclonal gammopathy after successful autologous blood stem cell transplantation and significant clinical improvement. *Nephrol Dial Transplant* 18: 2644–2647, 2003
 58. Crowley S, Feinfeld DA, Janis R: Resolution of nephrotic syndrome and lack of progression of heroin-associated renal amyloidosis. *Am J Kidney Dis* 13: 333–335, 1989
 59. Comenzo RL, Vosburgh E, Simms RW, Bergethon P, Sarnacki D, Finn K, Dubrey S, Faller DV, Wright DG, Falk RH, Skinner M: Dose-intensive melphalan with blood stem cell support for the treatment of AL amyloidosis: One-year follow-up in five patients. *Blood* 88: 2801–2806, 1996
 60. Dispenziera A, Kyle RA, Lacy MQ, Therneau TM, Larson DR, Plevak MF, Rajkumar SV, Fonseca R, Greipp PR, Witzig TE, Lust JA, Zeldenrust SR, Snow DS, Hayman SR, Litzow MR, Gastineau DA, Tefferi A, Inwards DJ, Micallef IN, Ansell SM, Porrata LF, Elliott MA, Gertz MA: Superior survival in primary systemic amyloidosis patients undergoing peripheral blood stem cell transplantation: A case-control study. *Blood* 103: 3960–3963, 2004
 61. Gertz MA, Lacy MQ, Dispenziera A, Gastineau DA, Chen MG, Ansell SM, Inwards DJ, Micallef IN, Tefferi A, Litzow MR: Stem cell transplantation for the management of primary systemic amyloidosis. *Am J Med* 113: 549–555, 2002
 62. Moreau P, Leblond V, Bourquelot P, Facon T, Huynh A, Caillet D, Hermine O, Attal M, Hamidou M, Nedellec G, Ferrant A, Audhuy B, Bataille R, Milpied N, Harousseau JL: Prognostic factors for survival and response after high-dose therapy and autologous stem cell transplantation in systemic AL amyloidosis: A report on 21 patients. *Br J Haematol* 101: 766–769, 1998
 63. Skinner M, Anderson J, Simms R, Falk R, Wang M, Libbey C, Jones LA, Cohen AS: Treatment of 100 patients with primary amyloidosis: A randomized trial of melphalan, prednisone, and colchicine versus colchicine only. *Am J Med* 100: 290–298, 1996
 64. Kyle RA, Gertz MA, Greipp PR, Witzig TE, Lust JA, Lacy MQ, Therneau TM: A trial of three regimens for primary amyloidosis: Colchicine alone, melphalan and prednisone, and melphalan, prednisone, and colchicine. *N Engl J Med* 336: 1202–1207, 1997
 65. Comenzo RL, Gertz MA: Autologous stem cell transplantation for primary systemic amyloidosis. *Blood* 99: 4276–4282, 2002
 66. Gertz MA, Lacy MQ, Dispenziera A, Ansell SM, Elliott MA, Gastineau DA, Inwards DJ, Micallef IN, Porrata LF, Tefferi A, Litzow MR: Risk-adjusted manipulation of melphalan dose before stem cell transplantation in patients with amyloidosis is associated with a lower response rate. *Bone Marrow Transplant* 34: 1025–1031, 2004
 67. Oran B, Wright DG, Seldin DC, McAneny D, Skinner M, Sanchowala V: Spontaneous rupture of the spleen in AL amyloidosis. *Am J Hematol* 74: 131–135, 2003
 68. Kumar S, Dispenziera A, Lacy MQ, Litzow MR, Gertz MA:

- High incidence of gastrointestinal tract bleeding after autologous stem cell transplant for primary systemic amyloidosis. *Bone Marrow Transplant* 28: 381–385, 2001
69. Choufani EB, Sancharawala V, Ernst T, Quillen K, Skinner M, Wright DG, Seldin DC: Acquired factor X deficiency in patients with amyloid light-chain amyloidosis: Incidence, bleeding manifestations, and response to high-dose chemotherapy. *Blood* 97: 1885–1887, 2001
70. Sancharawala V, Wright DG, Seldin DC, Dember LM, Finn K, Falk RH, Berk J, Quillen K, Skinner M: An overview of the use of high-dose melphalan with autologous stem cell transplantation for the treatment of AL amyloidosis. *Bone Marrow Transplant* 28: 637–642, 2001
71. Fadia A, Casserly LF, Sancharawala V, Seldin DC, Wright DG, Skinner M, Dember LM: Incidence and outcome of acute renal failure complicating autologous stem cell transplantation for AL amyloidosis. *Kidney Int* 63: 1868–1873, 2003
72. Leung N, Slezak JM, Bergstralh EJ, Dispenzieri A, Lacy MQ, Wolf RC, Gertz MA: Acute renal insufficiency after high-dose melphalan in patients with primary systemic amyloidosis during stem cell transplantation. *Am J Kidney Dis* 45: 102–111, 2005
73. Palladini G, Perfetti V, Obici L, Caccialanza R, Semino A, Adami F, Cavallero G, Rustichelli R, Virga G, Merlini G: Association of melphalan and high-dose dexamethasone is effective and well tolerated in patients with AL (primary) amyloidosis who are ineligible for stem cell transplantation. *Blood* 103: 2936–2938, 2004
74. Dispenzieri A, Lacy MQ, Rajkumar SV, Geyer SM, Witzig TE, Fonseca R, Lust JA, Greipp PR, Kyle RA, Gertz MA: Poor tolerance to high doses of thalidomide in patients with primary systemic amyloidosis. *Amyloid* 10: 257–261, 2003
75. Seldin DC, Choufani EB, Dember LM, Wiesman JF, Berk JL, Falk RH, O'Hara C, Fennessey S, Finn KT, Wright DG, Skinner M, Sancharawala V: Tolerability and efficacy of thalidomide for the treatment of patients with light chain-associated (AL) amyloidosis. *Clin Lymphoma* 3: 241–246, 2003
76. Palladini G, Perfetti V, Perlini S, Obici L, Lavatelli F, Caccialanza R, Invernizzi R, Comotti B, Merlini G: The combination of thalidomide and intermediate-dose dexamethasone is an effective but toxic treatment for patients with primary amyloidosis (AL). *Blood* 105: 2949–2951, 2005
77. Ozen S: Renal amyloidosis in familial Mediterranean fever. *Kidney Int* 65: 1118–1127, 2004
78. Gillmore JD, Lovat LB, Persey MR, Pepys MB, Hawkins PN: Amyloid load and clinical outcome in AA amyloidosis in relation to circulating concentration of serum amyloid A protein. *Lancet* 358: 24–29, 2001
79. Gottenberg JE, Merle-Vincent F, Bentaberry F, Allanore Y, Berenbaum F, Fautrel B, Combe B, Durbach A, Sibilia J, Dougados M, Mariette X: Anti-tumor necrosis factor alpha therapy in fifteen patients with AA amyloidosis secondary to inflammatory arthritides: A followup report of tolerability and efficacy. *Arthritis Rheum* 48: 2019–2024, 2003
80. Kisilevsky R, Lemieux LJ, Fraser PE, Kong X, Hultin PG, Szarek WA: Arresting amyloidosis in vivo using small-molecule anionic sulphonates or sulphates: Implications for Alzheimer's disease. *Nat Med* 1: 143–148, 1995
81. Gervais F, Chalifour R, Garceau D, Kong X, Laurin J, McLaughlin R, Morissette C, Paquette J: Glycosaminoglycan mimetics: A therapeutic approach to cerebral amyloid angiopathy. *Amyloid* 8[Suppl 1]: 28–35, 2001
82. Garceau D, Gurbindo C, Laurin J: Safety, tolerability and pharmacokinetic profile of Fibrillex™ (anti-AA amyloid agent) in healthy and renal impaired subjects. In: *Amyloid and Amyloidosis: The Proceedings of the IXth International Symposium on Amyloidosis*, Budapest, David Apathy, 2001, pp 116–118
83. Ericzon BG, Larsson M, Herlenius G, Wilczek HE: Report from the Familial Amyloidotic Polyneuropathy World Transplant Registry (FAPWTR) and the Domino Liver Transplant Registry (DLTR). *Amyloid* 10[Suppl 1]: 67–76, 2003
84. Olofsson BO, Backman C, Karp K, Suhr OB: Progression of cardiomyopathy after liver transplantation in patients with familial amyloidotic polyneuropathy, Portuguese type. *Transplantation* 73: 745–751, 2002
85. Holmgren G, Ericzon BG, Groth CG, Steen L, Suhr O, Andersen O, Wallin BG, Seymour A, Richardson S, Hawkins PN, et al.: Clinical improvement and amyloid regression after liver transplantation in hereditary transthyretin amyloidosis. *Lancet* 341: 1113–1116, 1993
86. Stangou AJ, Hawkins PN: Liver transplantation in transthyretin-related familial amyloid polyneuropathy. *Curr Opin Neurol* 17: 615–620, 2004
87. Suhr OB, Friman S, Ericzon BG: Early liver transplantation improves familial amyloidotic polyneuropathy patients' survival. *Amyloid* 12: 233–238, 2005
88. Gillmore JD, Booth DR, Rela M, Heaton ND, Rahman V, Stangou AJ, Pepys MB, Hawkins PN: Curative hepatorenal transplantation in systemic amyloidosis caused by the Glu526Val fibrinogen alpha-chain variant in an English family. *Q J Med* 93: 269–275, 2000
89. Zeldenrust S, Gertz M, Uemichi T, Bjornsson J, Wiesner R, Schwab T, Benson M: Orthotopic liver transplantation for hereditary fibrinogen amyloidosis. *Transplantation* 75: 560–561, 2003
90. Mousson C, Heyd B, Justrabo E, Rebibou JM, Tanter Y, Miguet JP, Rife G: Successful hepatorenal transplantation in hereditary amyloidosis caused by a frame-shift mutation in fibrinogen Aalpha-chain gene. *Am J Transplant* 6: 632–635, 2006
91. Gillmore JD, Stangou AJ, Tennent GA, Booth DR, O'Grady J, Rela M, Heaton ND, Wall CA, Keogh JA, Hawkins PN: Clinical and biochemical outcome of hepatorenal transplantation for hereditary systemic amyloidosis associated with apolipoprotein AI Gly26Arg. *Transplantation* 71: 986–992, 2001
92. Gertz MA, Lacy MQ, Dispenzieri A: Myeloablative chemotherapy with stem cell rescue for the treatment of primary systemic amyloidosis: A status report. *Bone Marrow Transplant* 25: 465–470, 2000
93. Casserly LF, Fadia A, Sancharawala V, Seldin DC, Wright DG, Skinner M, Dember LM: High-dose intravenous melphalan with autologous stem cell transplantation in AL amyloidosis-associated end-stage renal disease. *Kidney Int* 63: 1051–1057, 2003
94. Leung N, Griffin MD, Dispenzieri A, Haugen EN, Gloor JM, Schwab TR, Textor SC, Lacy MQ, Litzow MR, Cosio FG, Larson TS, Gertz MA, Stegall MD: Living donor kidney and autologous stem cell transplantation for primary

- systemic amyloidosis (AL) with predominant renal involvement. *Am J Transplant* 5: 1660–1670, 2005
95. Celik A, Saglam F, Dolek D, Sifil A, Soyulu A, Cavdar C, Temizkan A, Bora S, Gulay H, Camsari T: Outcome of kidney transplantation for renal amyloidosis: A single-center experience. *Transplant Proc* 38: 435–439, 2006
 96. Sherif AM, Refaie AF, Sobh MA, Mohamed NA, Sheashaa HA, Ghoneim MA: Long-term outcome of live donor kidney transplantation for renal amyloidosis. *Am J Kidney Dis* 42: 370–375, 2003
 97. Keven K, Sengul S, Kutlay S, Ekmekci Y, Anadol E, Nerzizoglu G, Ates K, Erturk S, Erbay B: Long-term outcome of renal transplantation in patients with familial Mediterranean fever amyloidosis: A single-center experience. *Transplant Proc* 36: 2632–2634, 2004
 98. Ozdemir BH, Ozdemir FN, Sezer S, Sar A, Haberal M: Among therapy modalities of end-stage renal disease, renal transplantation improves survival in patients with amyloidosis. *Transplant Proc* 38: 432–434, 2006
 99. Hawkins PN: Serum amyloid P component scintigraphy for diagnosis and monitoring amyloidosis. *Curr Opin Nephrol Hypertens* 11: 649–655, 2002
 100. Hawkins PN: Studies with radiolabelled serum amyloid P component provide evidence for turnover and regression of amyloid deposits in vivo. *Clin Sci (Lond)* 87: 289–295, 1994
 101. Mirov GJ, Lai Z, Lashuel HA, Peterson SA, Strang C, Kelly JW: Inhibiting transthyretin amyloid fibril formation via protein stabilization. *Proc Natl Acad Sci U S A* 93: 15051–15056, 1996
 102. Sacchetti JC, Kelly JW: Therapeutic strategies for human amyloid diseases. *Nat Rev Drug Discov* 1: 267–275, 2002
 103. Miller SR, Sekijima Y, Kelly JW: Native state stabilization by NSAIDs inhibits transthyretin amyloidogenesis from the most common familial disease variants. *Lab Invest* 84: 545–552, 2004
 104. Soto C, Sigurdsson EM, Morelli L, Kumar RA, Castano EM, Frangione B: Beta-sheet breaker peptides inhibit fibrillogenesis in a rat brain model of amyloidosis: Implications for Alzheimer's therapy. *Nat Med* 4: 822–826, 1998
 105. Hrnčić R, Wall J, Wolfenbarger DA, Murphy CL, Schell M, Weiss DT, Solomon A: Antibody-mediated resolution of light chain-associated amyloid deposits. *Am J Pathol* 157: 1239–1246, 2000
 106. Pepys MB, Herbert J, Hutchinson WL, Tennent GA, Lachmann HJ, Gallimore JR, Lovat LB, Bartfai T, Alanine A, Hertel C, Hoffmann T, Jakob-Roetne R, Norcross RD, Kemp JA, Yamamura K, Suzuki M, Taylor GW, Murray S, Thompson D, Purvis A, Kolstoe S, Wood SP, Hawkins PN: Targeted pharmacological depletion of serum amyloid P component for treatment of human amyloidosis. *Nature* 417: 254–259, 2002
 107. Dember LM: Emerging treatment approaches for the systemic amyloidoses. *Kidney Int* 68: 1377–1390, 2005

Access to UpToDate on-line is available for additional clinical information
at <http://www.jasn.org/>